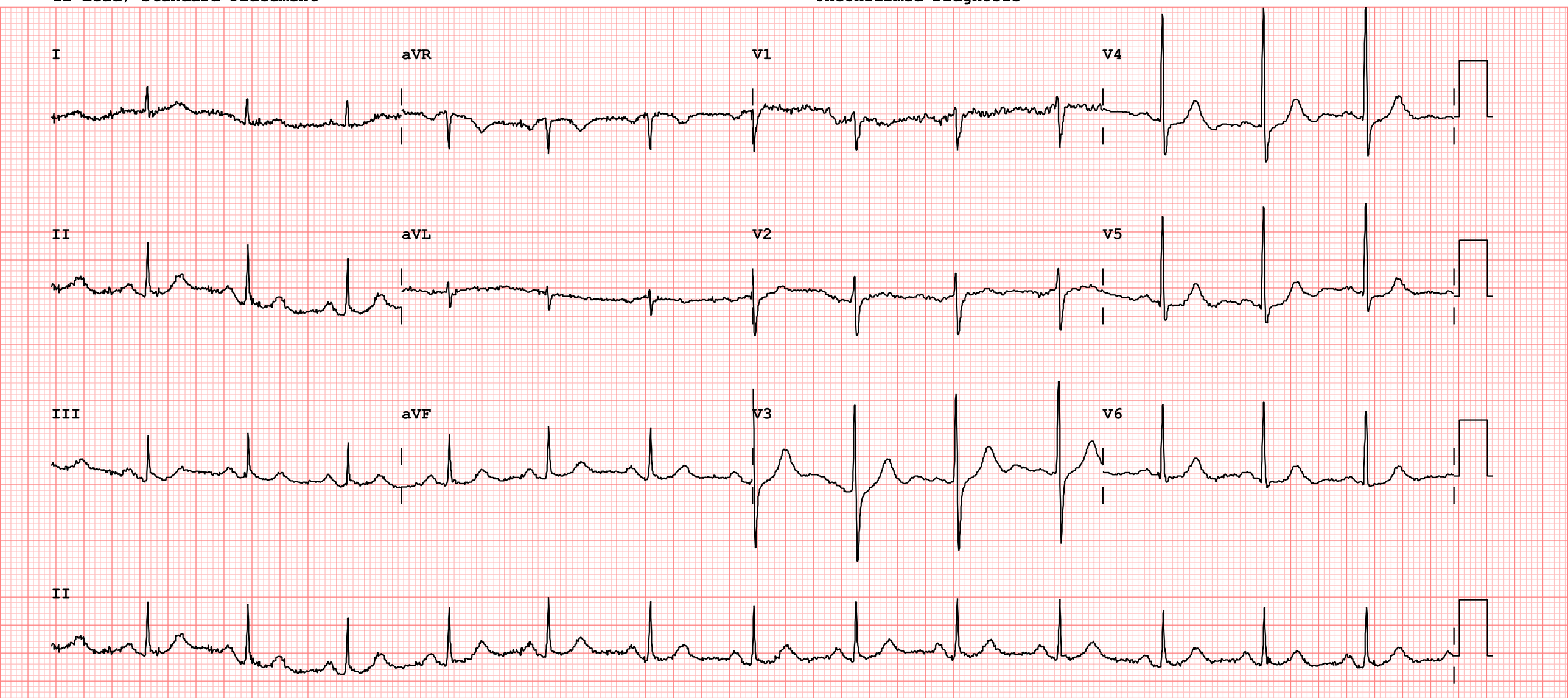
LINGAMPELLI MALLAIAH 27/11/2020 13:17:43

70 Years Male SRINIVASA HEART CENTRE,HNK,WGL.

Rate	83	. SINUS RHYTHM	normal P axis, V-rate 50- 99
RR	723	. PROBABLE LEFT ATRIAL ENLARGEMENT	P >50mS, <-0.10mV V1
PR	151	. NONSPECIFIC INTRAVENTRICULAR CONDUCTION DELAY	QRSd >115mS, not LBBB/RBBB
QRSD	116		
QT	387		
QTcB	455		
QTcF	431		
--AXIS--			
P	74		
QRS	77		
T	75		

- ABNORMAL ECG -

12 Lead; Standard Placement Unconfirmed Diagnosis



Device: Speed: 25 mm/sec Limb: 10 mm/mV Chest: 10.0 mm/mV F 60~ 0.15-150 Hz 100B CL P?